CASE 07

GENERAL INFORMATION:

- **Sex:** Male
- **Age: 40**
- **Address:** Pacchanta, Ocongate – Cusco
- **Occupation:** Farmer

EXTRAORAL EXAM - FRONTAL

EXTRAORAL EXAM - PROFILE

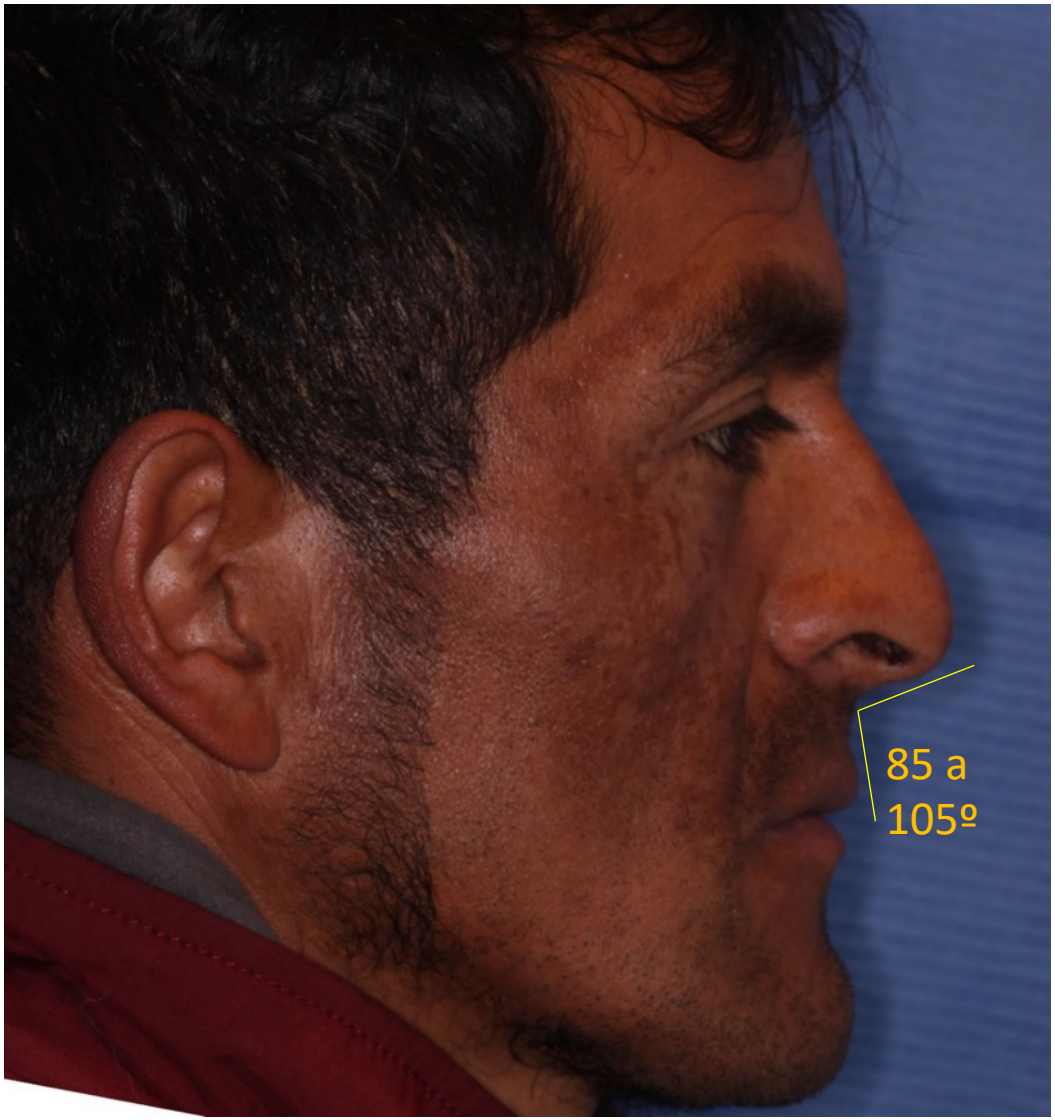

INTRAORAL EXAM

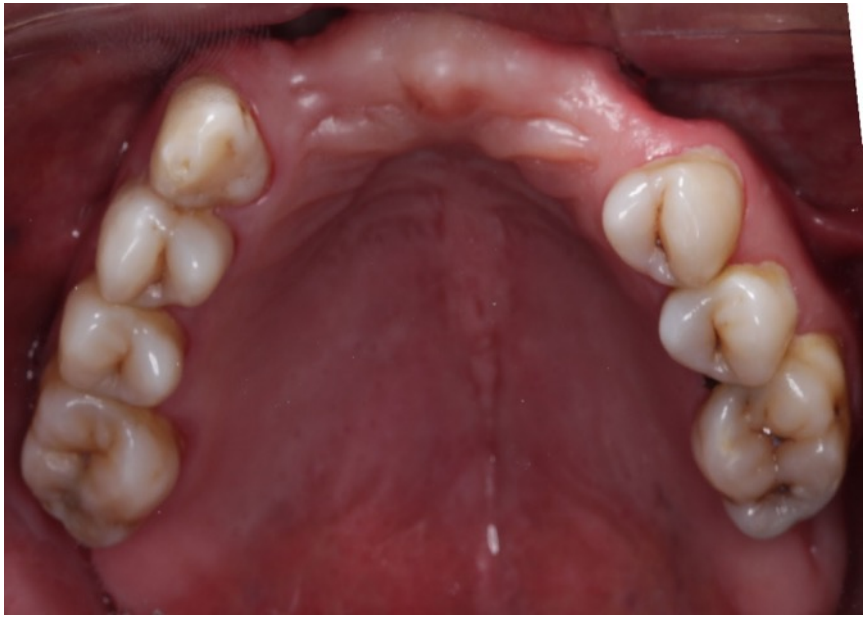

INTRAORAL EXAM

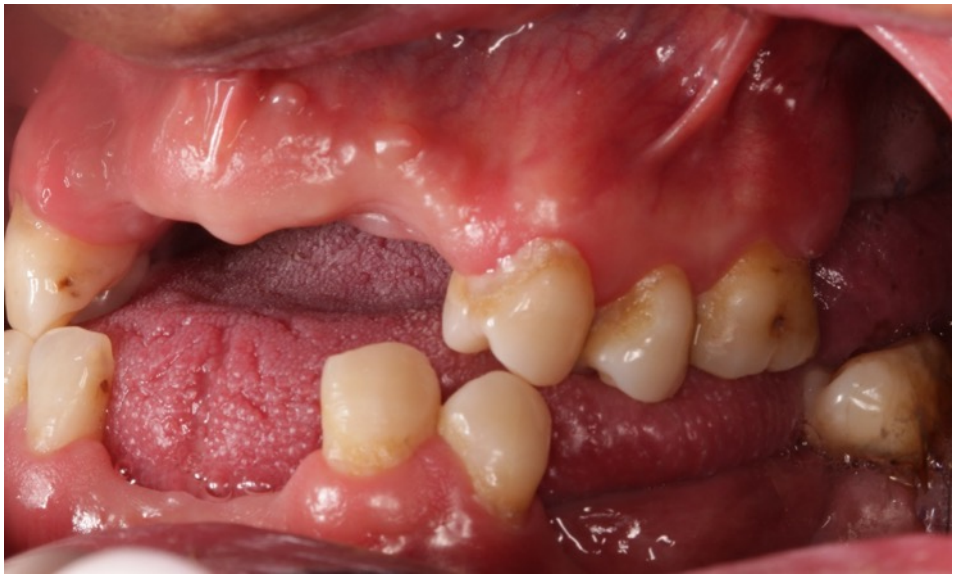

X-RAYS & ODONTOGRAM

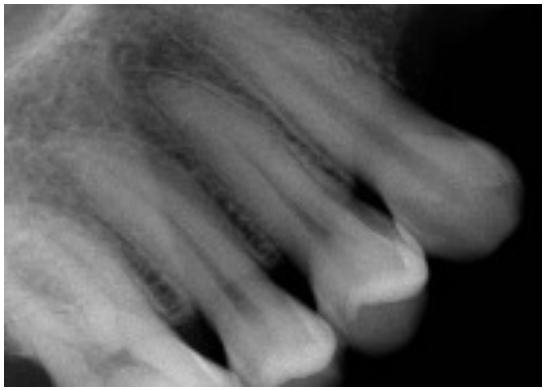

Pieza 1.3 – 1.6

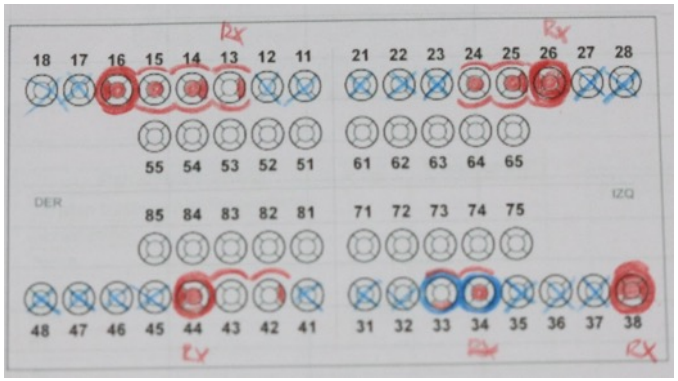

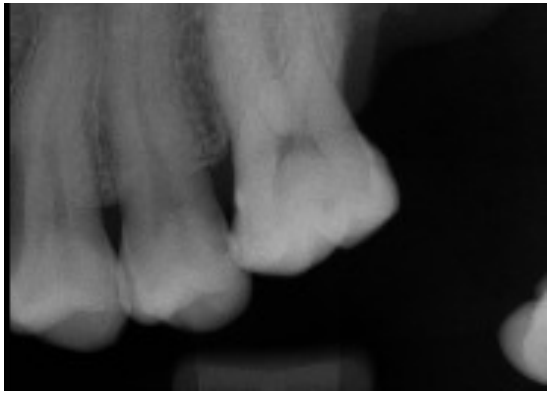

Pieza 2.4 -2.6

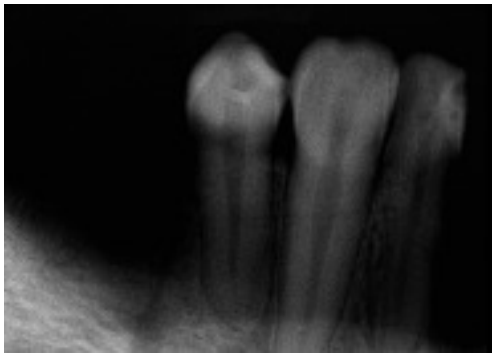

Pieza 4.4 – 4.2

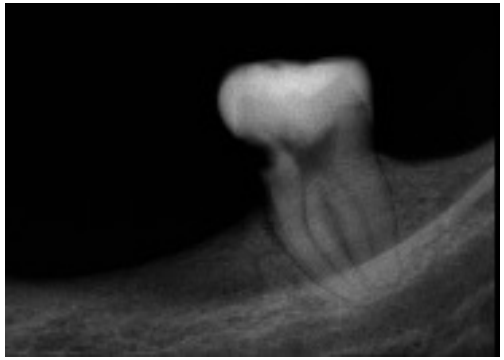

Pieza 3.8

DIAGNOSIS

- **Gingivitis associated with plaque**
- **Dentin caries**
- **Partial bimaxillary edentulous**

TREATMENT

- **Dental cleaning**
- **Fillings**
- **Bimaxillary dentures**

CLINICAL PROTOCOL

CLINICAL PROTOCOL

1st session

- Clinical exam
- Primary impressions
- Cast model parallelization
- Customized trays ellaboration

2nd session

- Biostatic preparation
- Definitive impressions

3rd session

- Metal structure try in
- Intermaxillary registration
- Articulation in articulator
- Artificial teeth selection

CLINICAL PROTOCOL

4th session
- Teeth try in

5th session
- Installation

6th session
- Follow up

➢ METAL TRY IN & INTERMAXILLARY REGISTRATION

➢ARTIFICIAL TEETH SELECTION

➢WAX

➢TEETH TRY IN

➢TEETH TRY IN

Regular position

Smiling

➢TEETH TRY IN

Regular position

Smiling

➢INSTALLATION

➢INSTALLATION

➢BEFORE

➢AFTER

➢BEFORE

➢AFTER

con corazón

Secours Dentaire International

Dental-Aid International