



CASE 11

GENERAL INFORMATION:

- **Sex:** Male
- **Age:** 26
- **Address:** Pacchanta, Ocongate – Cusco
- **Occupation:** Driver

EXTRAORAL EXAM- FRONTAL



EXTRAORAL EXAM- PROFILE



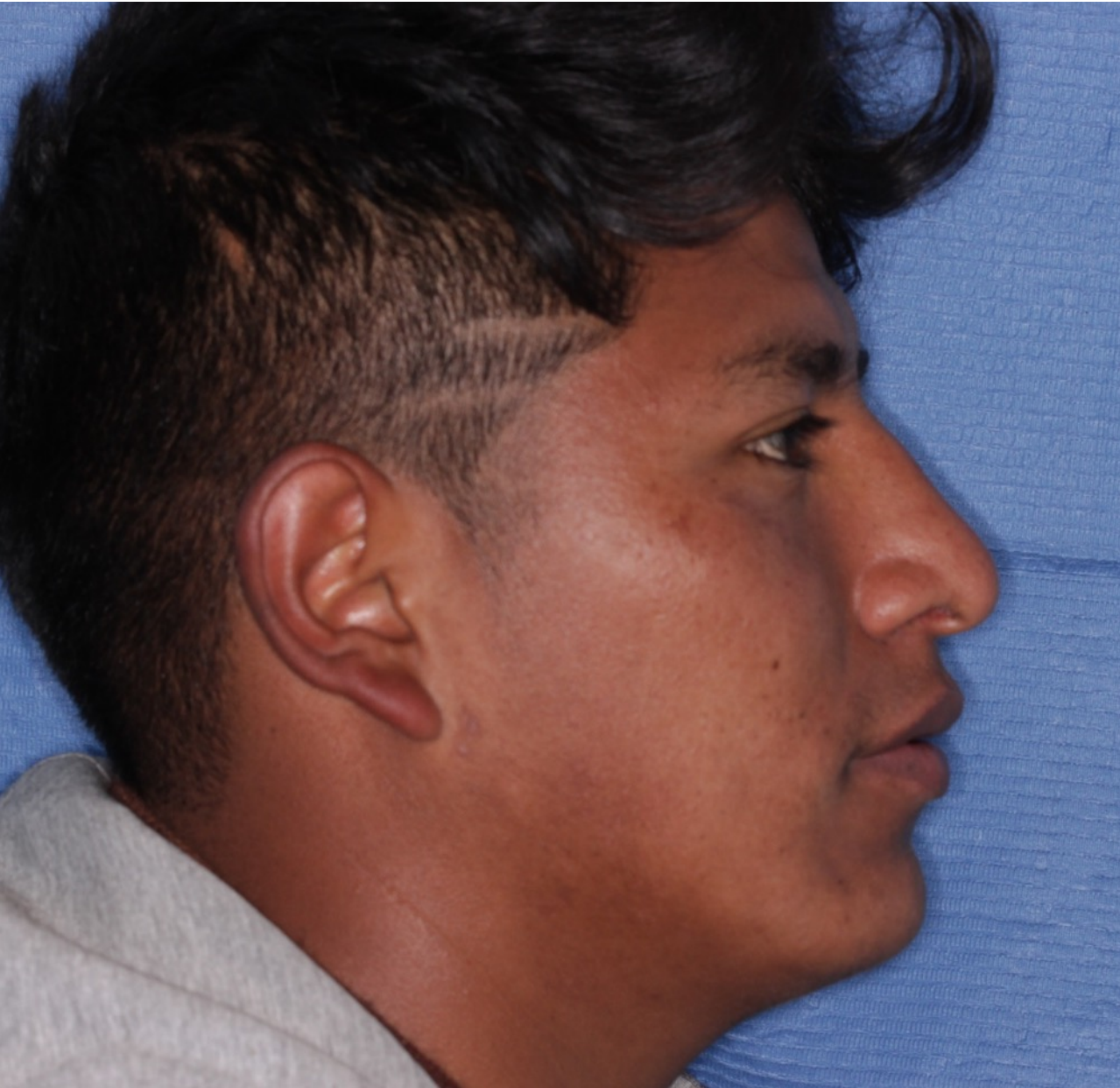

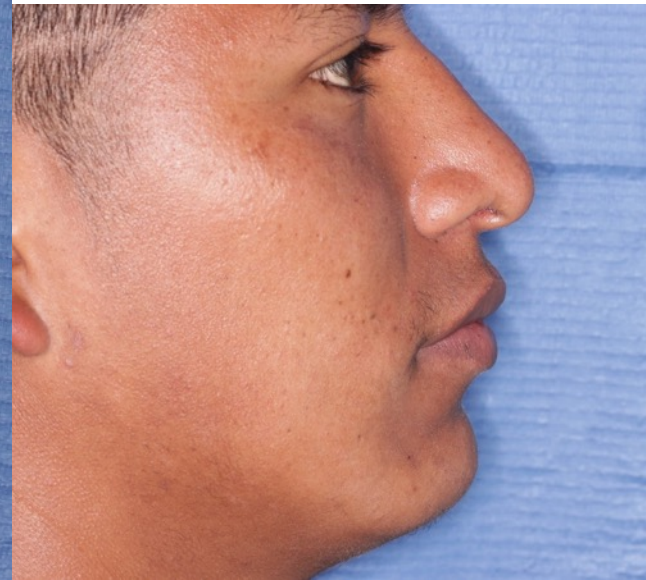

INTRAORAL EXAM



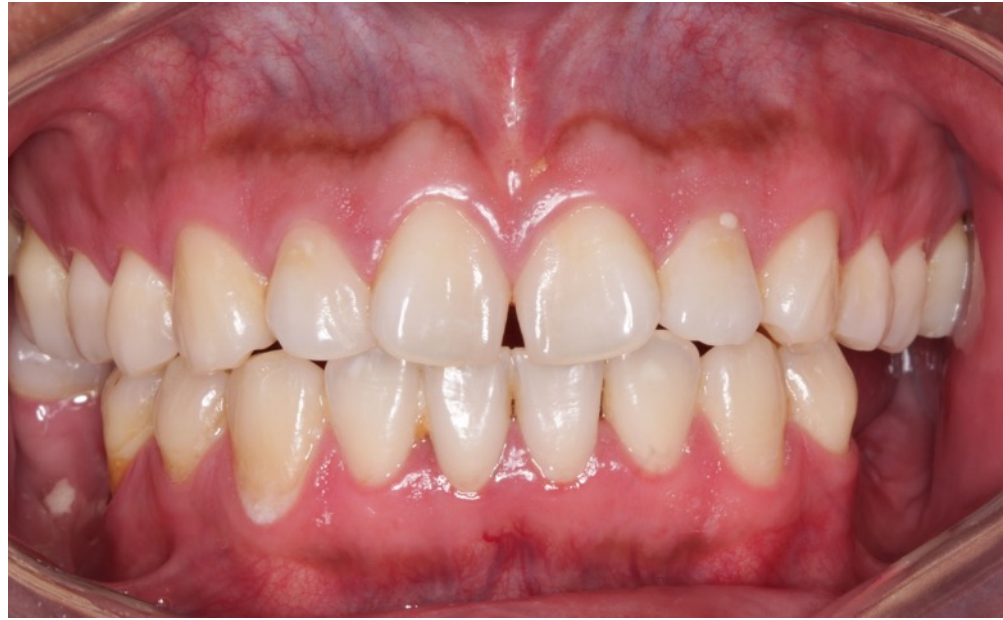

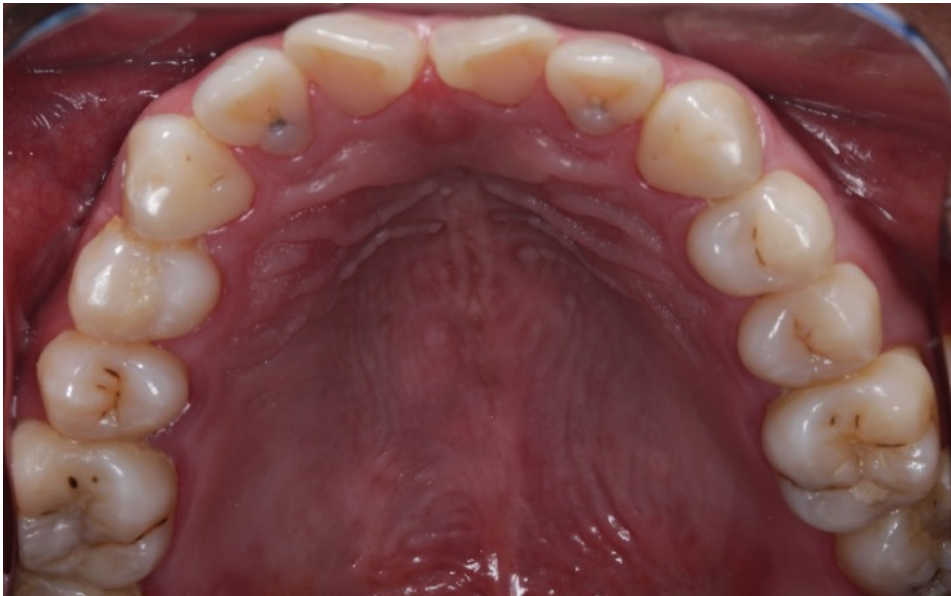

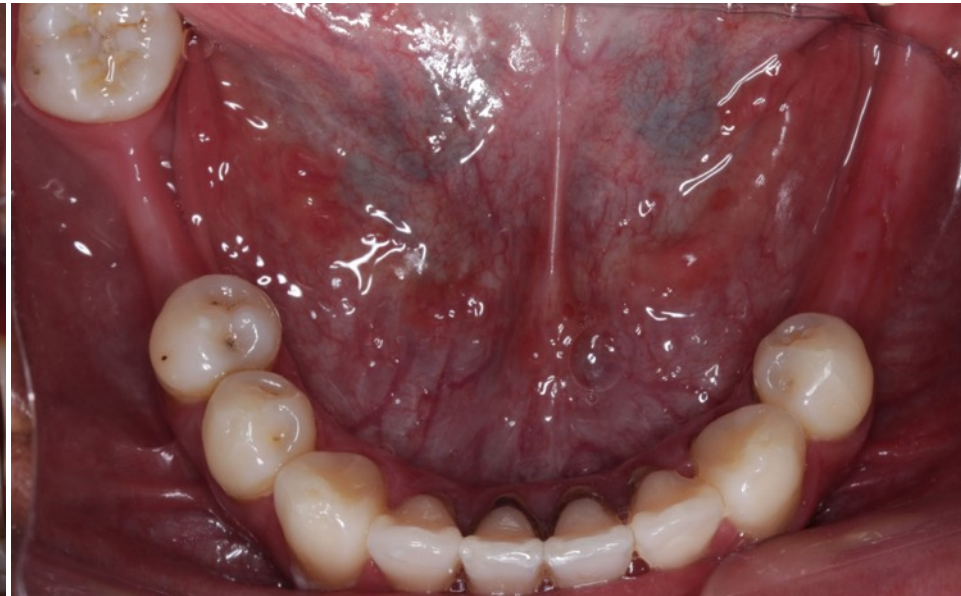

INTRAORAL EXAM



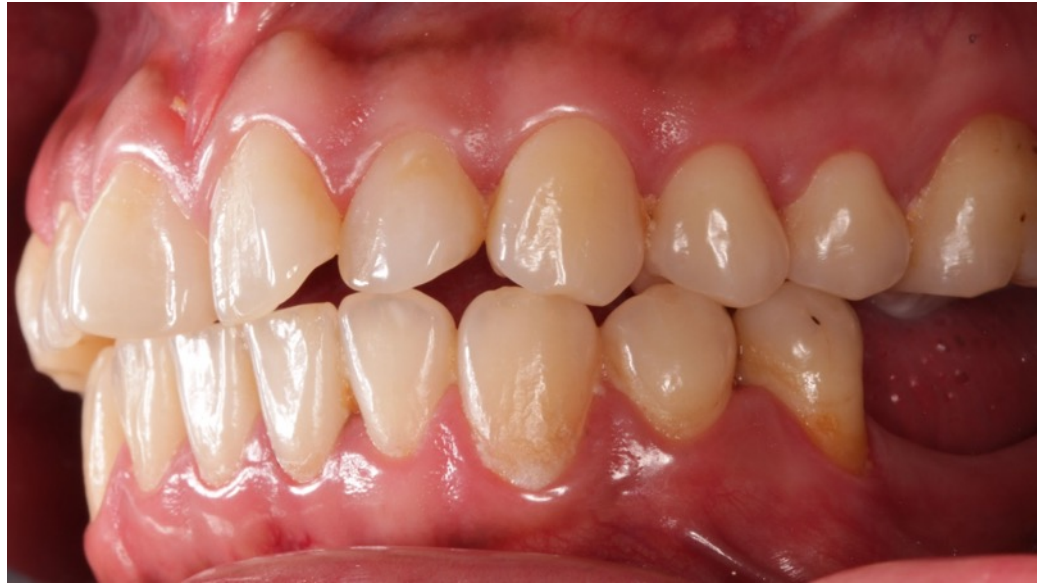

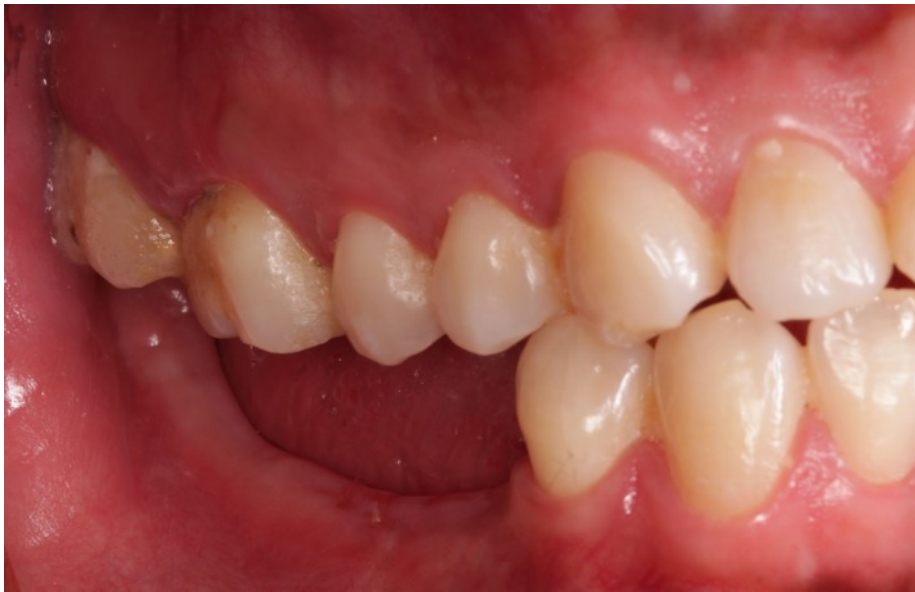

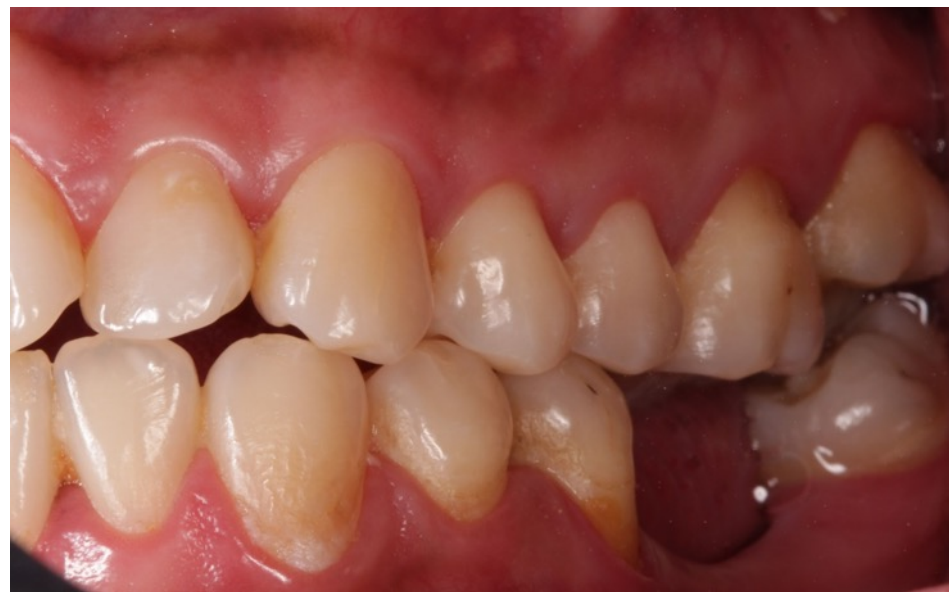

DIAGNOSIS

- Gingivitis associated with plaque
- Dentin caries
- Partial bimaxillary edentulous

TREATMENT

- Dental cleaning
- Fillings
- Bimaxillary dentures

CLINICAL PROTOCOL

CLINICAL PROTOCOL

1st session

- Clinical exam
- Primary impressions
- Cast model parallelization
- Customized trays elaboration

2nd session

- Biostatic preparation
- Definitive impressions

3rd session

- Metal structure try in
- Intermaxillary registration
- Articulation in articulator
- Artificial teeth selection

CLINICAL PROTOCOL

4th
session

- Teeth try in

5th
session

- Installation

6th
session

- Follow up

➤ DEFINITIVE IMPRESSION



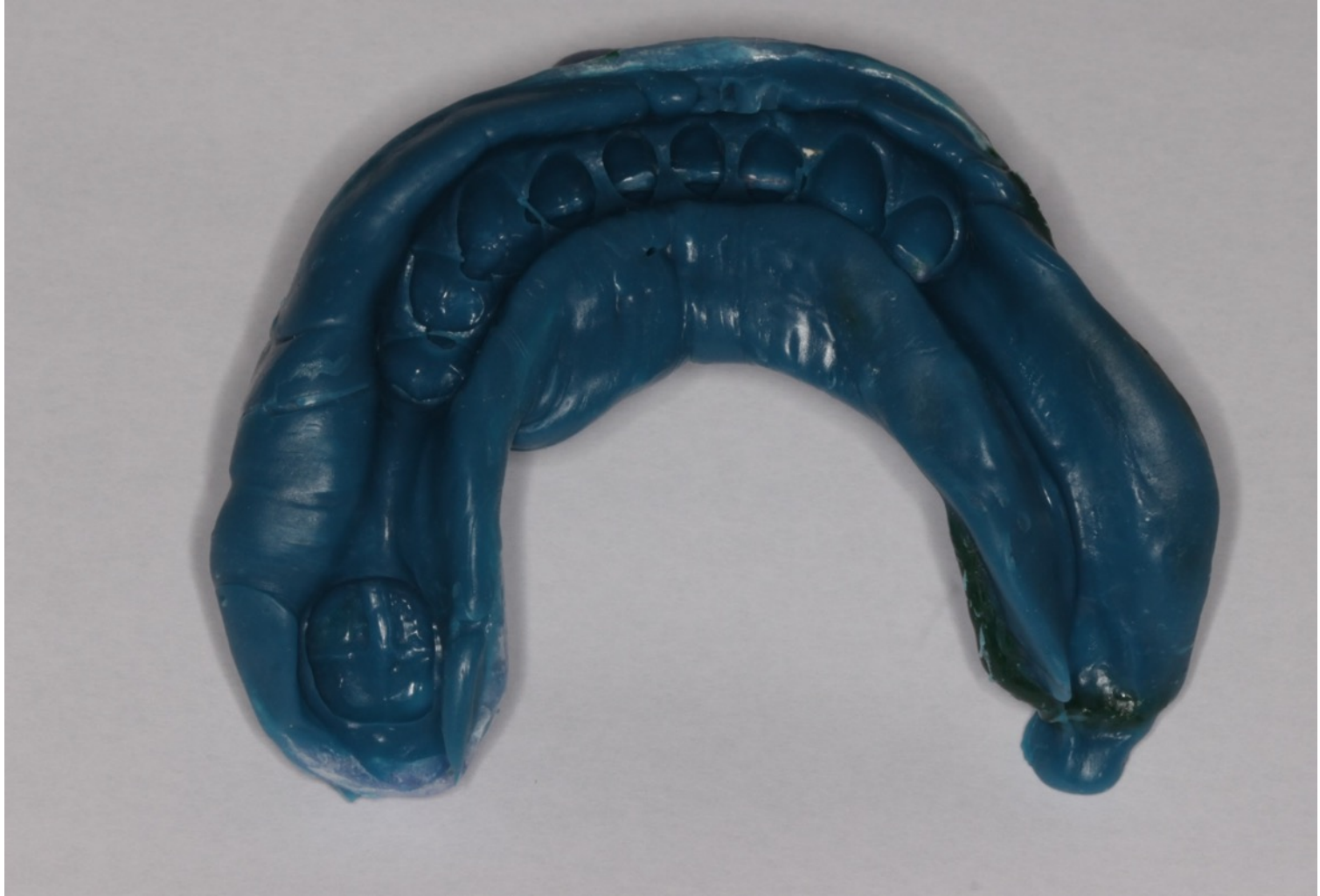

➤ INTERMAXILLARY REGISTRATION

