con corazón

Secours Dentaire International
Dental-Aid International

CASE 12

GENERAL INFORMATION:

- **Sex:** Male
- **Age:** 62
- **Address:** Pacchanta - Ocongate

EXTRAORAL EXAM - FRONTAL

EXTRAORAL EXAM - PROFILE

INTRAORAL EXAM

INTRAORAL EXAM

X-RAY & ODONTOGRAM

Pieza 2.4 – 2.6

Pieza 4.4

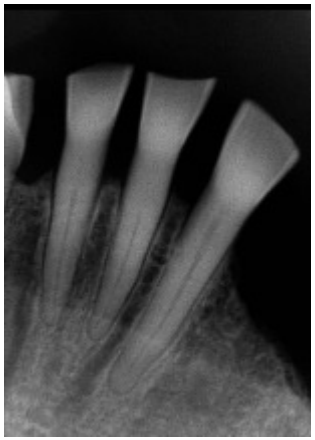

Pieza 4.1 – 3.2

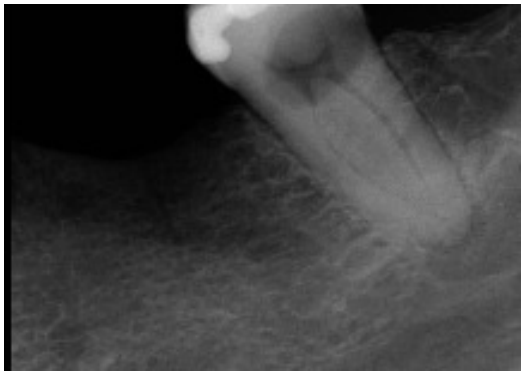

Pieza 3.6

DIAGNOSIS

- **Gingivitis associated with plaque**
- **Dentin caries**
- **Partial bimaxillary edentulous**

TREATMENT PLAN

- **Dental cleaning**
- **Fillings**
- **Bimaxilar provisional masticatory surfaces**
- **Bimaxilar partial denture**

CLINICAL PROTOCOL

➢DEFINITIVE IMPRESSION

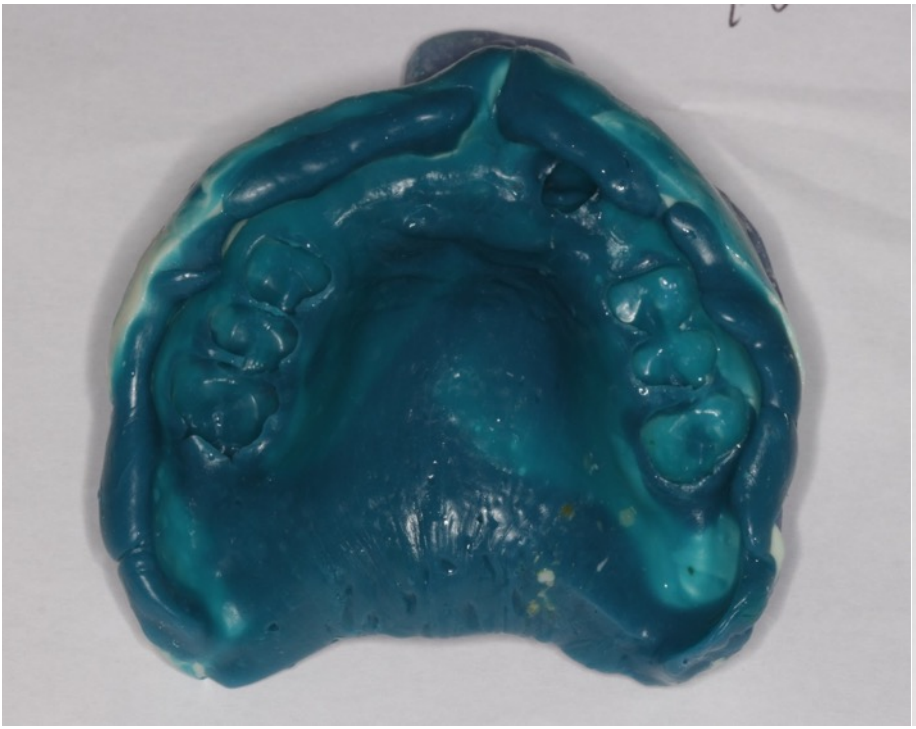

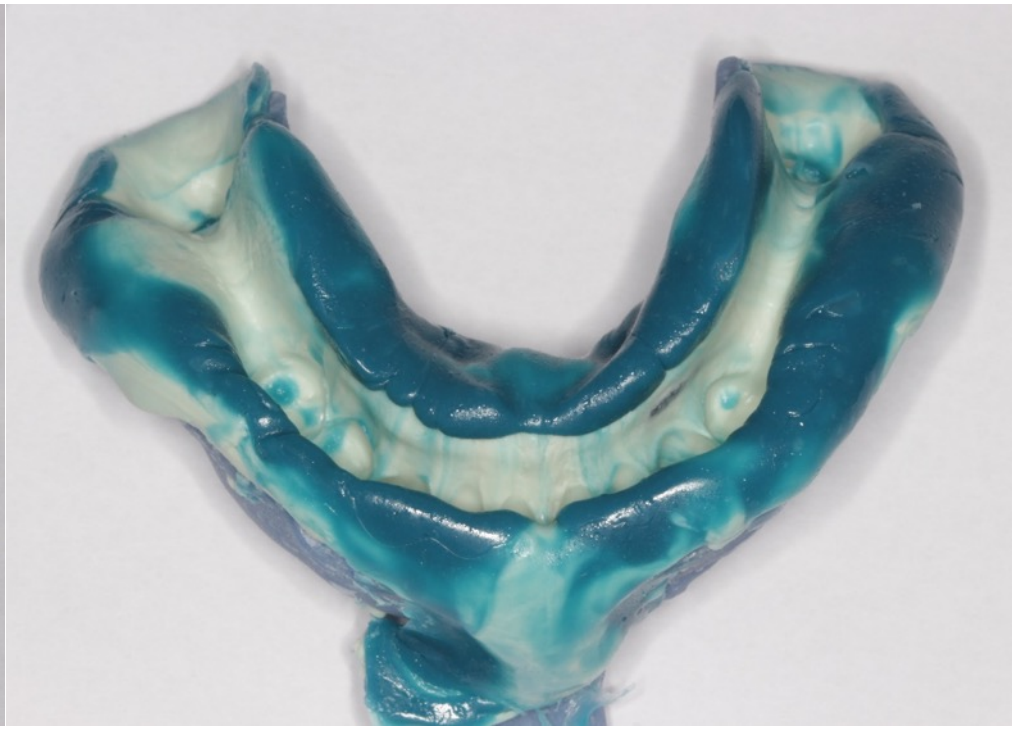

➢TEETH SELECTION

➢INTERMAXILLARY REGISTRATION

➢TEETH WAX UP

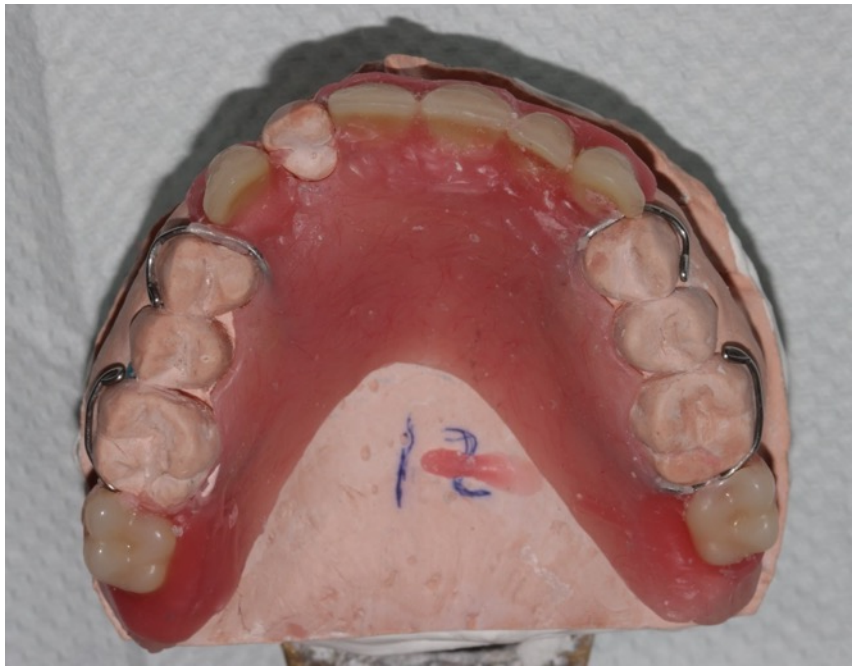

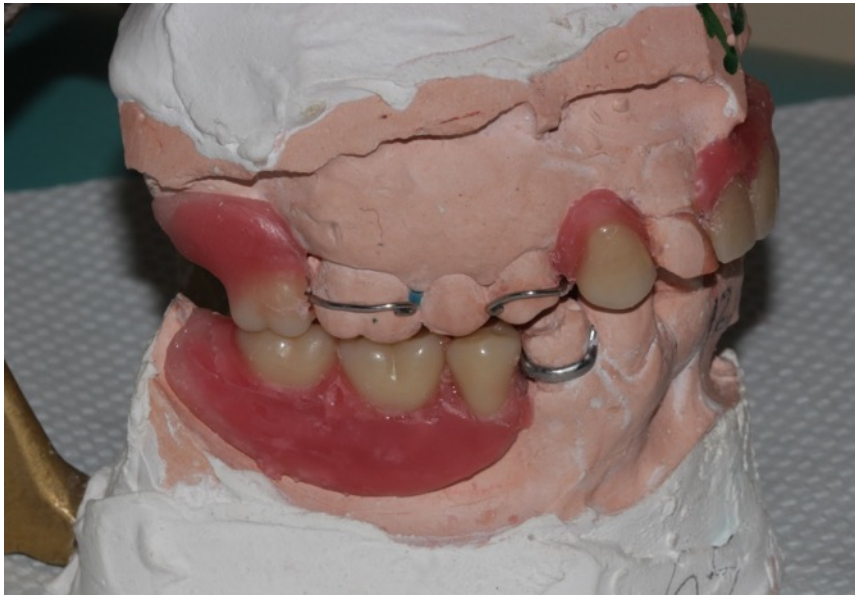

➢TEETH TRY IN

➢ACRILIZATION

Partial provisional with masticatory surfaces

➢INSTALLATION

➢BEFORE

➢AFTER

- Without denture
- With denture

con corazón

Secours Dentaire International

Dental-Aid International